122871
E65-E72



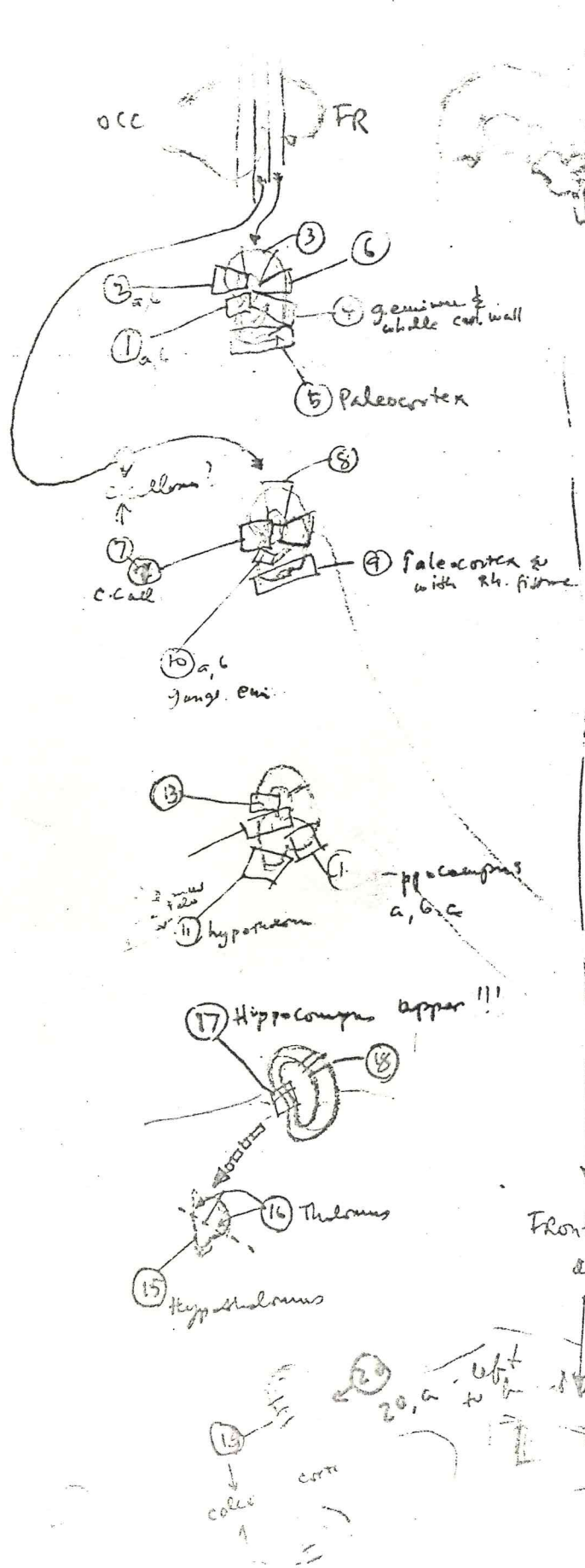

Inactivation

OCC
shallow cal. fibre

22 midline cerebellum (in thick)
23 next slice - ~ 1µm from midline
24 lateral end of cerebellar hemisphere (dr
cerebellum
25 - thin slice from the left hemisphere

26 Corpus ganglio-thalamic (a, b, c)

27 inferior colliculus

28 - cervical sp. cord

29 lumbar sp. cord

30 Eye

Auto radi

1- hemisom

2- b

3-

4-

Golgi
Success

1 Frontal

2

3

4

5 OCC

Thalamus

Fronto-occipital direction

122871

E65-E72

Mother 755-70 - according the record is in the
65-th day of gestation and Dec. 11. 71. ~~to~~

Weight: 5.2

Injection 52 mC (i.v.)

Rich. Novakowski from Good samples ...

The offspring to be sacrificed ^{after} ~~at~~ the end of 2nd PNH.

($\frac{1}{4}$) ($\frac{1}{2}$) ($\frac{1}{4}$)

Perfusion with fine cannula - 10.5 0 + 10

Skull was opened - calvarium cut off, brain exposed
Left in situ. However, the hemisphere were
separated in midsagittal plane and right
hemisphere slit in the same plane. Both
eyes were sketched.

CRL

CRL: 78 mm

E65-E72

DATE

122871

Comments

Block

Age

thick IM

IM before

thin
sectionedlooked
at

IM after

grids
cut + stained

1 ab

ab

2 b

b

3

✓ + thin

4 ab

ab

5

✓

6

✓

7

✓

8

✓

9

✓

10 ab

ab

11 ab

ab

12

✓

13 ab

ab

14 abc

✓ Rich
a bc

15

✓

16

✓

17 abc

abc

18

19

20

21

22

23

24

✓

25

26 abcd

a, thin, bcd

27

✓

28

29

30

14a

Block filed
Rich =R22 [slides
Hipp I.]